





Paediatric Intensive Care Unit

Atrial ECG UHL Paediatric Intensive Care Guideline

Staff relevant to:	Staff working within UHL PICU	
Approval date:	February 2023	
Version:	4	
Revision due:	February 2026	
Written by: Reviewed by:	A Osman, S Robinson & A Duke Atika Iqbal	
Trust Ref:	C60/2016	

Contents

1. Introduction	1
1. Introduction	1
2. Indications	2
3. Methods	2
4. Safety	2
5. Example ECGs	
A GUIDE TO ATRIAL ECG (WARD 1)	3
A GUIDE TO ATRIAL ECG(PICU)	4
6. Education and Training	5
7. Monitoring Compliance	5
8. Supporting References	5
9 Key Words	6

1. Introduction

Postoperative arrhythmias, especially those of supraventricular origin, are a common complication after cardiac surgery. However, in tachycardic or broad QRS complex arrhythmias, the p wave on the standard 12-lead ECG may be obscured, making evaluation of atrial activity difficult.

Atrial ECGs record cardiac activity directly from the surface of the atrium via temporary pacing wires, providing a distinct spike representing atrial depolarisation. In conjunction with conventional surface ECGs, atrial ECGs offer a quick method of clarifying ambiguous rhythms, allowing for appropriate diagnosis and management.

Page 1 of 6

Next Review: March 2026

2. Indications

An atrial ECG should be considered in any post-operative patient who develops a tachycardia in which there are concerns about atrial activity, particularly those in which:

- Atrial depolarisation is not clearly visible on a standard surface ECG
- The relationship between atrial and ventricular electrical activity is unclear
- Wide QRS complex rhythms need to be defined (e.g., distinguishing ventricular tachycardia from supraventricular tachycardia with a bundle branch block or aberrant conduction)
 - Clarification of tachyarrhythmia's with a narrow QRS complex is needed when the arrhythmia mechanism is unclear

Note: Pacing wires should not be disconnected from an unstable patient who is reliant on temporary pacing. If unsure, discuss with the intensivist on call.

3. Methods

Attach the 4 limb leads to a standard 12-lead ECG machine as normal Attach any one of the atrial pacing wires to the V2 lead Select a 3-lead mode, choosing leads I, aVF and V2 Start a manual print-out, pressing stop when desired length is reached Lead V2 will show the atrial ECG, with I and aVF available for comparison

4. Safety

Principles of general electrical safety apply with the use of temporary invasive pacing. Gloves should always be worn when handling pacing electrodes to prevent micro-shock because even small amount of electrical current can cause serious dysrhythmias if transmitted to the heart.

5. Example ECGs

Standard (3-lead) ECG

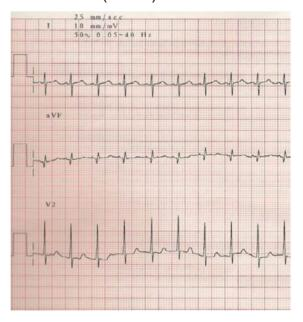

Atrial ECG (V2 = atrial)

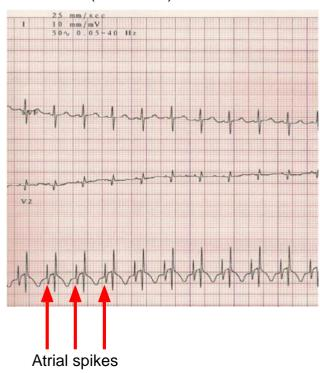

Page 2 of 6

Title: Atrial FCGs

V: 4 Approved by: Children's Quality & Safety Board: March 2023

Trust Ref No: C60/2016

NB: Paper copies of this document may not be most recent version. The definitive version is held in the. Policies and Guidelines

Next Review: March 2026

A GUIDE TO ATRIAL ECG (WARD 1)

Step 1

Attach 4 limb leads to standard ECG machine

Step 2

 Attach any of the atrial pacing wires to V2 Lead

Step 3

• Turn on ECG machine

Step 4

Press Rhythm icon on the display screen

Step 5

- Wait for 1 minute
- (Bullet A will appear on the right top corner and show countdown)

Step 6

Machine will print rhythm strip after 1 minute.

Conventionally wires coming out from right side of sternum are Atrial Pacing wires. Always put on gloves while performing atrial ECG. Never touch pacing wires without wearing gloves.

If chid is reliant on temporary pacing Discuss with Intensivist.

Page 3 of 6

NB: Paper copies of this document may not be most recent version. The definitive version is held in the. Policies and Guidelines

A GUIDE TO ATRIAL ECG(PICU)

Step 1

Attach 4 limb leads to standard ECG machine

Step 2

 Attach any of the atrial pacing wires to V2 Lead

Step 3

Turn on ECG machine

Step 4

 Press button just below the Rhythm icon (At the bottom of the display screen)

Step 5

- Wait for 1 minute
- (Rhythm icon will appear on the right side of screen and show countdown)

Step 6

Machine will print rhythm strip after 1 minute.

Conventionally wires coming out from right side of sternum are Atrial Pacing wires. Always put on gloves while performing atrial ECG. Never touch pacing wires without wearing gloves.

NB: Paper copies of this document may not be most recent version. The definitive version is held in the. Policies and Guidelines

If chid is reliant on temporary pacing Discuss with Intensivist.

Page 4 of 6

6. Education and Training

Training and raising awareness are on-going processes. On-going awareness is promoted through the induction and continuous bedside teaching. Training is provided for medical staff during lunchtime teaching (Wednesdays) and other sessions, and at junior doctors' induction training. Nursing education is supported by the Practice Development teams, and nursing educators.

7. Monitoring Compliance

None currently identified

8. Supporting References

Batra AS and Balaii S (2008). Post operative temporary epicardial pacing: When, how and why? Annals of pediatric cardiology, 1(2), 120.

Dorostkar PC and Dick II M (1995). Pediatric cardiovascular intensive care: Arrhythmia management. Progress in Pediatric Cardiology, 4(3), 149-160.

Drew BJ, Califf RM, Funk M, Kaufman ES, Krucoff MW, Laks MM, Macfarlane PW, Sommargren C, Swiryn S, Van Hare GF (2004. Practice Standards for Electrocardiographic Monitoring in Hospital Settings An American Heart Association Scientific Statement From the Councils on Cardiovascular Nursing, Clinical Cardiology, and Cardiovascular Disease in the Young: Endorsed by the International Society of Computerized Electrocardiology and the American Association of Critical-Care Nurses. Circulation, 110(17), 2721-2746.

Finkelmeier, B A; Salinger, M H(1984) The atrial electrogram: its diagnostic use following cardiac surgery Critical care nurse; 1984; vol. 4 (no. 5); p. 42-46

Lister, J W(1969)Role of Intra-atrial electrograms in clinical interpretation of arrhythmias. The Medical annals of the District of Columbia; May 1969; vol. 38 (no. 5); p. 255-256.

McRae ME, Chan A and Imperial-Perez F (2010). Cardiac Surgical Nurses' Use of Atrial Electrograms to Improve Diagnosis of Arrhythmia. American Journal of Critical Care, 19(2), 124-133.

Miller JN and Drew BJ (2007). Atrial electrograms after cardiac surgery: Survey of clinical practice. American Journal of Critical Care, 16(4), 350-356.

Moltedo JM, Rosenthal GL, Delaney J, Mello D, Snyder CS (2007). The utility and safety of temporary pacing wires in postoperative patients with congenital heart disease. The Journal of Thoracic and Cardiovascular Surgery, 134(2), 515-516.

Schultz CK and Woodall CE (1989). Using epicardial pacing electrodes. Journal of Cardiovascular Nursing, 3(3), 25-33.

Waldo AL, Henthorn RW and Plumb VJ (1984). Temporary epicardial wire electrodes in the diagnosis and treatment of arrhythmias after open heart surgery. The American journal of surgery, 148(2), 275-283.

Yabek SM, Akl BF, Berman W, Neal JF, Dillon T (1980). Use of atrial epicardial electrodes to diagnose and treat postoperative arrhythmias in children. The American Journal of

Page 5 of 6

9. Key Words

Arrhythmias,	Atrial,	Electrogram,	ECG,	Epicardial Pacing	

The Trust recognises the diversity of the local community it serves. Our aim therefore is to provide a safe environment free from discrimination and treat all individuals fairly with dignity and appropriately according to their needs.

As part of its development, this policy and its impact on equality have been reviewed and no detriment was identified.

CONTACT AND REVIEW DETAILS						
Guideline Lead (Name and Title)	Executive Lead					
Atika Iqbal – Higher Specialty Doctor	Chief Medical					
Details of Changes made during review:						
Ward 30 changed to ward 1						

Next Review: March 2026